

PICTURE OF ULCER 3

ACCELERATED TISSUE REPAIR WITH ELECTRO-ACUSCOPE THERAPY

The following sequence of photographs illustrate the effectiveness of Electro-Acuscope/Myopulse therapy for wound healing applications.¹

DIAGNOSIS: Decubitus Ulcer

HISTORY: One year old ulcer with no improvement. All medications were unsuccessful.

THERAPY: Electro-Acuscope treatments one time per day from 8/14/90, through 9/10/90. Treatment time was 20 minutes per day with two brass alloy plates placed on the wound perimeter. Instrument settings were 10 minutes at 160 Hz and 10 minutes at 80 Hz, with the Intensity set at 100 to 300 μ A.



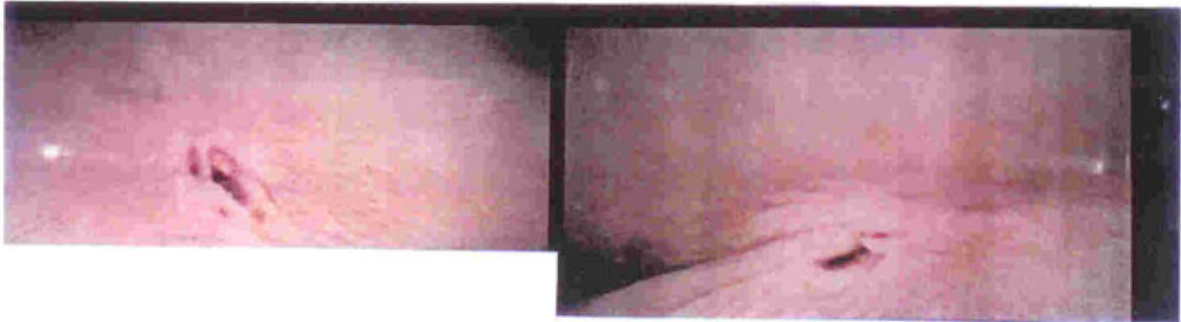

8/14/90 - pre treatment

8/23/90 - 14th treatment



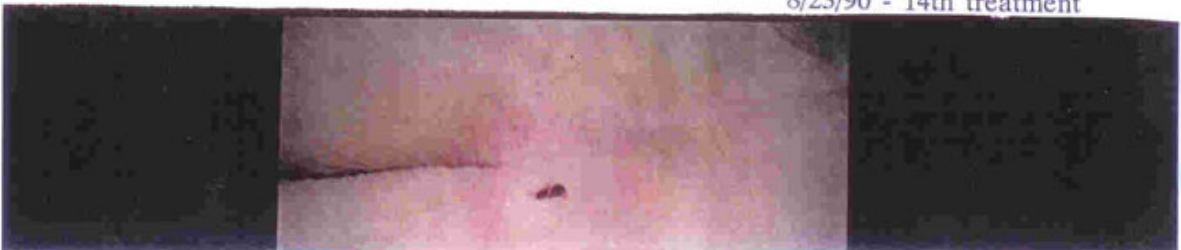

9/10/90 - 24th treatment

¹ Photos courtesy of Christy Graves, M.D., Paula Simon, P.T., Director of Physical Therapy, Northshore Regional Medical Center in Slidell, Louisiana and Gwen Poulson, C.O.R.T., Director of Electrical Therapy at the clinic of Christy Graves, M.D.