

**PICTURE OF ULCER 5**



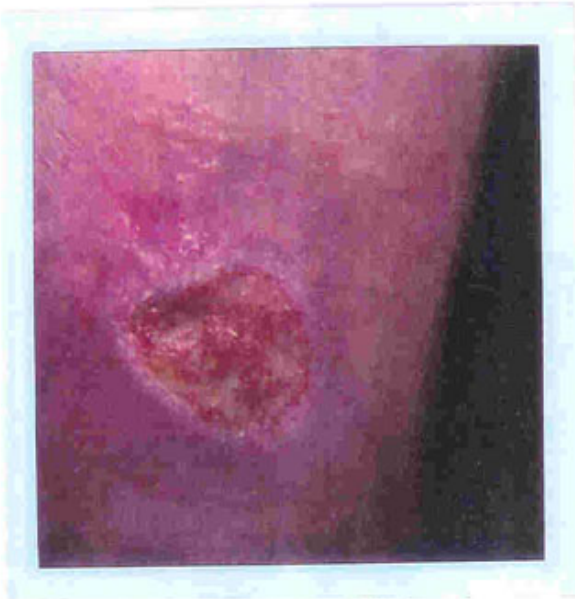

CAROLYN RAGSDALE  
8/10/88  
2.5cm X 2.1cm



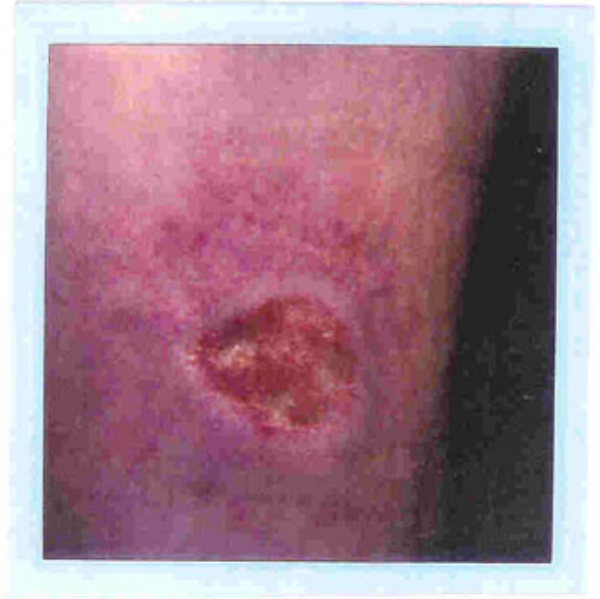

8/16/88  
30 min. post Rx

DIABETIC DECUBITUS ULCER  
9 MONTHS OF WHIRLPOOL TREATMENT WITH NO IMPROVEMENT  
ELECTRO-ACUSCOPE TREATMENTS STARTED ON 8/10/88



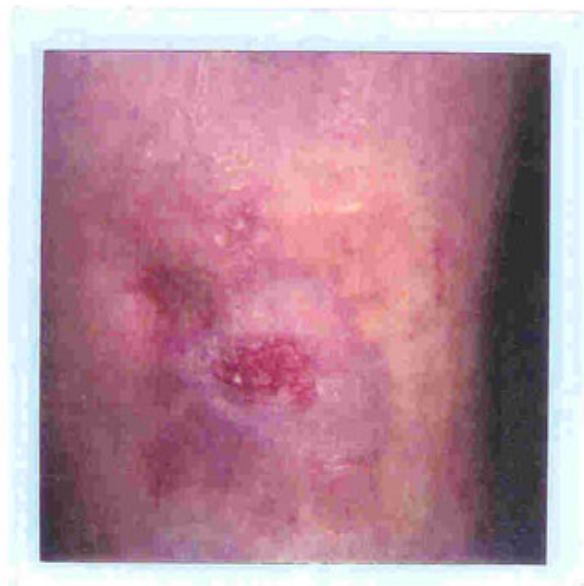

9/15/88



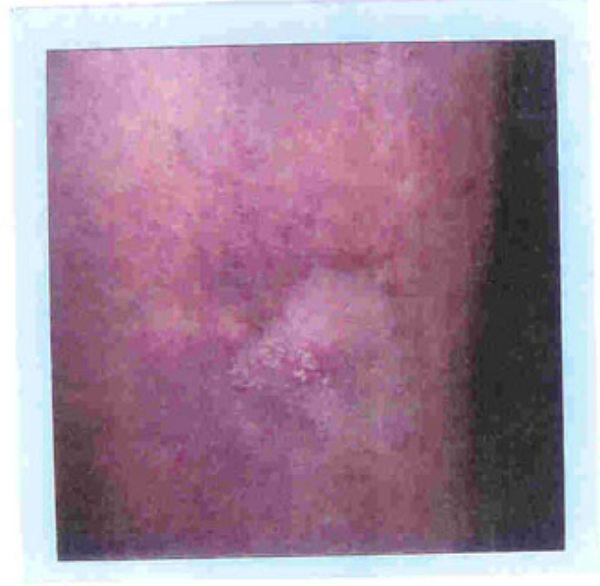

10/20/88  
Healed